Clavicle, Patella, Ribs, and Sternum...oh my

Clavicle



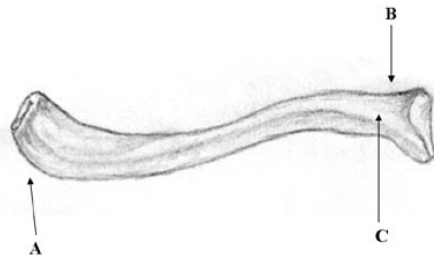

- **Collar Bone**
- **A. Acromial End**
- **B. Sternal End**
- **C. Impression for Costoclavicular Ligament**

Patella



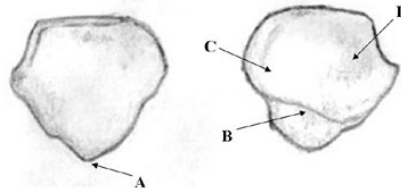

- Knee-cap
- A. Apex
- B. Surface for Patella Ligament
- C. Facet for Medial Condyle of Femur
- D. Facet for Lateral Condyle of Femur

Ribs and Sternum



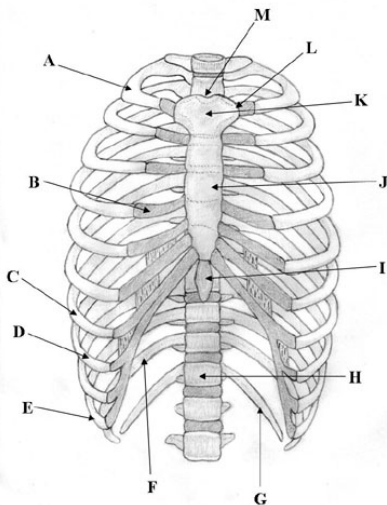

- A. First Rib
 - (number others as you go down)
- B. Costal Cartilage
- C. Seventh Rib
- D. Eighth Rib
- E. Tenth Rib
- F. Eleventh Rib
 - A floating rib
- G. Twelfth Rib
 - A floating rib
- H. T12
- I. Xiphoid Process
- J. Body of Sternum
- K. Manubrium
- L. Clavicular Notch
- M. Jugular Notch